Actiology of Spontaneous Intracerebral Haemorrhage in Young Adults Admitted at a Tertiary Care Hospital in Dhaka

¹Mohammad Enayet Hussain, ²Quazi Deen Mohammad, ³Monsur Habib, ⁴Md. Azharul Hoque, ⁵Md. Badrul Alam and ⁶Md. Abdullah Yusuf

¹Department of Neurology, National Institute of Neurosciences and Hospital, Dhaka, Bangladesh
 ^{2,4,5}Department of Neurology, National Institute of Neurosciences, Dhaka, Bangladesh
 ³Department of Neurology, Dhaka Medical College, Dhaka, Bangladesh
 ⁶Department of Microbiology, National Institute of Neurosciences, Dhaka, Bangladesh

Article history Received: 17-07-2015 Revised: 20-08-2015 Accepted: 11-09-2015

Corresponding Author: Mohammad Enayet Hussain Department of Neurology, National Institute of Neurosciences and Hospital, Dhaka, Bangladesh Email: enayetdmc@yahoo.com Abstract: Spontaneous Intracerebral Haemorrhage (SICH) in young adult occurs due to multiple risk factors. The purpose of the present study was to determine the aetiological factors of spontaneous intracerebral haemorrhage in the young adult patients. This case control study was carried out in the Department of Neurology, Department of Neurosurgery and Department of Internal Medicine at Dhaka Medical College Hospital, Dhaka from September 2010 to August 2011 for a period of one (01) year. Patients aged 15 to 45 years who presented with spontaneous intracerebral haemorrhage were taken as case (Group A) and those more than 45 years of age with spontaneous intracerebral haemorrhage were taken as control (Group B). All the aetiological factors were recorded in a predesigned data sheet. A total of 430 patients with clinical feature of stroke were admitted through emergency and outpatient department during the study period, of which 152(35.34%) patients had spontaneous intracerebral haemorrhage. Based on the inclusion and exclusion criteria 35 patients were recruited from 15-45 years age range as case and 25 patients were recruited as control. The risk factors of SICH in younger patients were arteriovenous malformation (45.7%), toxaemia of pregnancy (31.4%), hypertension (17.1%), cavernous angioma (2.9%), bleeding disorder (2.9%) and coagulation disorder (2.9%). In patients >45 years most of the ICH was due to HTN (52%) followed by arteriovenous malformation (20%). In conclusion arteriovenous malformation is the most common aetiological factors of young stroke patients followed by hypertension and toxaemia of pregnancy.

Keywords: Intracerebral Haemorrhage, Young Patients, Aetiology

Introduction

Spontaneous Intracerebral Hemorrhages (SICH) account for approximately 10% of all stroke cases (Mohr *et al.*, 1978). The incidence of ICH in people aged <35 years has been estimated to be 0.3/100 000 (Wolf *et al.*, 1992; Drury *et al.*, 1984). The frequency of ICH among a series of stroke in young adults varies from 0.7 to 40% (Nencini *et al.*, 1988; Bevan *et al.*, 1990a). The etiologic spectrum of ICH in young people is also different than that in the older individuals and includes vascular malformations (Toffol *et al.*, 1987a), hypertension (Fuh *et al.*, 1994) and drug use (Caplan *et al.*, 1982).

The 30-day case mortality of SICH is 40 to 50% (Broderick, 1994). Many of the patients who survive become disabled for the rest of their life. Whenever it occurs in younger persons, they may have a longer period of time to live with their disability and this increases the risk of other medical complications among these patients. The loss of productivity of a young person makes him a burden not only for his family but also for the country. Therefore, prevention remains the most important means of reducing its morbidity and mortality. Effective prevention requires understanding the aetiological factors of SICH and the population subgroups at greatest risk. While a specific



© 2015 Mohammad Enayet Hussain, Quazi Deen Mohammad, Monsur Habib, Md. Azharul Hoque, Md. Badrul Alam and Md. Abdullah Yusuf,. This open access article is distributed under a Creative Commons Attribution (CC-BY) 3.0 license.

definition of "young stroke" is lacking, the vast majority of authors consider "young stroke" pertaining to individuals less than 45 years of age. Different studies have included different age range (0 to 49 years) for study of intracerebral hemorrhage, but in most of the studies age group 15 to 45 years has been considered as the standard age group for the study of stroke. The aim of this study was to find out the underlying etiological factors in young patients (15-45 years) with spontaneous (i.e., non-traumatic) intracerebral hemorrhage.

Materials and Methods

This case control study was carried out in the Department of Neurology, Department of Neurosurgery and Department of Internal Medicine at Dhaka Medical College Hospital, Dhaka from September 2010 to August 2011 for a period of one (01) year. Patients with the age of 15 to 45 years with the clinical features of spontaneous intracerebral hemorrhage confirmed by CT-scan were taken as case (Group A) and more than 45 years of age with intracerebral haemorrhage confirmed by CT-scan were taken as control (Group B). Patients with traumatic intracerebral hemorrhage, subarachnoid hemorrhage and who were unwilling to take part were excluded from the study. Detail history was taken and thorough physical examination was performed in all patients by the investigator and findings were recorded. The information regarding age, sex, risk factors, clinical presentation were recorded on a data collection sheet. Then it was reviewed by a senior consultant neurologist before final diagnosis. Investigations like CBC, plasma glucose, BT, CT, Prothrombin time, fasting lipid profile, serum creatinine, urine R/E, serum electrolytes, ECG and chest x-ray were done. Among the special investigations MRA, CTA and DSA were done as appropriate. DSA was done only when neuroimaging like MRA or CTA failed to identify a suspected vascular malformation. The aetiology of ICH was defined in accordance with the criteria described by (Ruiz-Sandoval et al., 1999). Statistical analysis was performed by using SPSS version 12.0 (USA). Appropriate statistical methods were applied for data analysis and comparison. The significance of data was done with 95% confidence interval taking p value <0.05 as significant.

Results

Among 430 consecutive stroke patients admitted in the Neurology, Neurosurgery and Medicine department of Dhaka Medical College Hospital through emergency and outpatient department 152(35.3%) patients had intracerebral hemorrhage. Among these 152 patients, 50(32.9%) patients were in the 15-45 years of age group of which 2 patients died before the investigation for the aetiological search was completed, 9 patients were unwilling to participate in this study and 4 patients were unable to undergo the thorough investigations required for etiological search. Therefore the rest 35 patients were finally recruited in this study as case (group A). Again 102(67.1%) out of 152 ICH patients were more than 45 years of which 21 patients died of various complications before etiological search was completed, 31 patients refused to undergo expensive investigations for etiological search and the rest 25 patients were unwilling to give the consent to participate in this study. Therefore the rest 25 patients were recruited as control (group B) for this study (Fig. 1).

The mean age of patients in group-I was 30.9 ± 10.5 years with range from 16 to 45 years and in group-II 59.6 \pm 9.2 years with range 46 to 84 years. Maximum number of patients in group-I were found in the age group 16-25 years (15) and in group-II 56-65 years (11) (Table 1).

The most common causes of ICH in group I were rupture of an AVM in 16 (45.7%) patients, HTN in 6 (17.1%), toxaemia of pregnancy in 3 (31.4%) out of 11 female patients. Cavernous angioma 1(2.9%), bleeding disorder 1(2.9%) and coagulation disorder 1(2.9%) were among other causes of ICH. In group II the most common causes of ICH were HTN in 13(52%) patients whereas rupture of AVM was the cause of ICH in 5 (20%) patients. In both groups cause remains unidentified in 7 patients (Group-I 20%, group II 28%) (Table 2).

Table 1. Age and Sex distribution of the study patients (n = 60)

Table 1. Age and Sex distribution of the study patients $(n - 60)$				
Variables	Group A	Group B	P Value	
Age (mean \pm SD)	30.9±10.5	59.6±9.2		
Sex				
Male	24(68.6%)	16(64.0%)	0.711	
Female	11(31.4%)	9(36.0%)		
*male: female ratio	y = 2.1			

male: female ratio = 2:1

Table 2. Aetiological factors of ICH among the study population				
	Group A	Group B		
Aetiology	(n = 35)	(n = 25)	P Value	
AVM	16(45.7%)	5(20.0%)	0.039	
HTN	6(17.1%)	13(52.0%)	0.004	
Cavernous angioma	1(2.9%)	0(0.0%)	0.583	
Toxemia of pregnancy	3(31.4%)	0(0.0%)	0.144	
Bleeding disorder	1(2.9%)	0(0.0%)	0.583	
Coagulation disorder	1(2.9%)	0(0.0%)	0.583	
Undetermined	7(20.0%)	7(28.0%)	0.650	

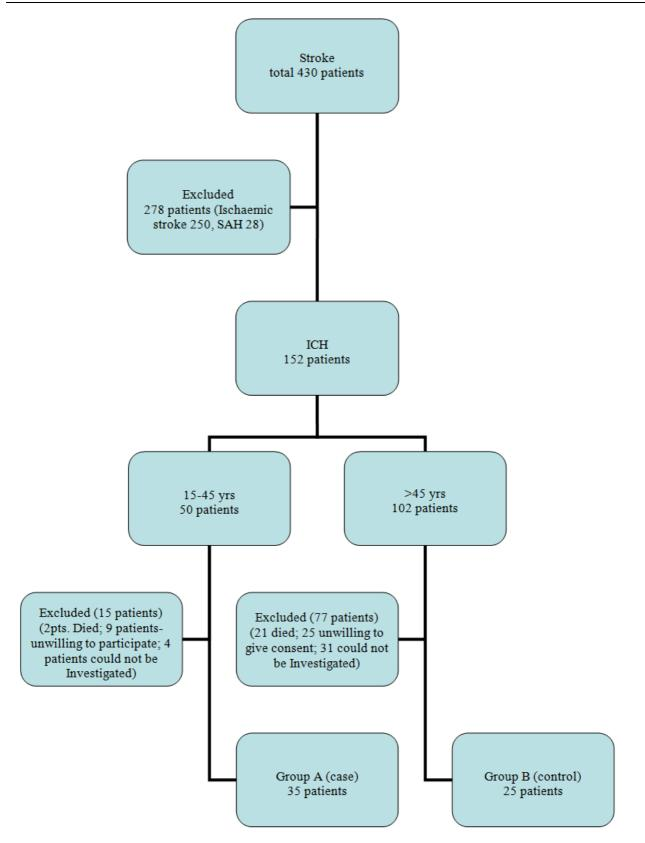

Fig. 1. Flow chart of the patients recruitment

Discussion

In the current study the mean age of patients in group-I was 30.9 ± 10.5 and most (15) of the patients were in the age group 16-25. On the other hand the mean age of patients in group-II was 56.65 ± 9.2 and most patients (11) in this group were between 56-65 years. The male and female ratio in this study is almost 2:1 which is slightly higher than those reported from elsewhere (Bevan *et al.*, 1990b). May be this is a reflection of low tendency of female patients for seeking medical advice in tertiary hospital rather relying on treatment of rural doctors as in other parts of the developing world.

In this study 6 different types of causes were found in the younger age group. Ruptured Arteriovenous Malformation (AVM) was found to be the most common (45.71%) spontaneous cause of intracerebral hemorrhages. The other causes found in this group are hypertension (17.1%), toxemia of pregnancy 3/11 (31.4%), cavernous angioma (2.85%), bleeding disorder (2.85%), coagulation disorder (2.85%). In 20% no cause could be determined. On the other hand in the older age group the most common cause was hypertension (52%). Ruptured AVM was the cause of hemorrhage in 20%. No cause could be determined in 28%. So it is clear from the study that the most common cause of ICH in younger age group is vascular malformation particularly AVM (p = 0.039) whereas in the older age group it is hypertension (p = 0.004). In this study no patient was found to have ICH due to drug abuse, vasculitis, Moyamoya disease because of the rarity of the diseases and probably also due to inclusion of a small number of patients.

Among 16 patients with ICH due to AVM in younger age group, 13 (81.25%) were lobar in location. Rests 3 were located in the basal ganglia, brainstem and cerebellum. In the older age group out of 5, 3 (60%) were located in the lobar region and 2 (40%) in the basal ganglia. Hayward (1976) found in his study that 57% of ICH secondary to a ruptured AVM was lobar. Ruiz-Sandoval *et al.* (1999) found among 67 patients with ICH and AVM, 45 (67%) were lobar in location.

Hypertension as a cause of ICH was most common in individuals aged >31 years. In this study 5 of the 6 patients of ICH due to hypertension in group-I were of age >40 years, only one being the age of 32 years. Interestingly 2(33.3%) of the 6 patients were unaware of the presence of hypertension and in those in whom hypertension had been previously diagnosed (4), three were on irregular antihypertensive drug (50%). In this group no secondary cause was found for hypertension. Ruiz-Sandoval *et al.* (1999) in their study of intracerebral hemorrhage in young people (15-40 years) found rupture of an AVM as the most common cause (33%), followed by cavernous angioma (16%), hypertension (11%) which matches this study to some extent. Toffol et al. (1987b) in their study of nontraumatic intracerebral hemorrhage in 72 young adults (15-45 years) found ruptured AVM as the most common cause (29.1%) of intracerebral hemorrhage, second being hypertension (15.3%). In 23.6% the cause remained undetermined. Lin and Howng (1997) in their study of nontraumatic intracerebral hemorrhage in 91 young adult (15-40 years) found ruptured AVM and hypertension as the leading causes. They could not identify the underlying cause of hemorrhage in 25.3% patients. Lacy et al. (1984) reported in a study of stroke patients (17-44 years) where the identified causes were ruptured AVM, hypertension, sympathomimetic drug abuse and bacterial endocarditis. Hilton-Jones and Warlow (1982) reviewed their experience with 15 patients younger than 45 years who had nontraumatic ICH seen on CT. 5 probable causes like vascular hypertension, polyarteritisnodosa, malformation, bacterial endocarditis and hemophilia were identified. Hayward (1976) found that a non-traumatic ICH, seen on CT but not usually associated with aneurysmal rupture or primary hypertensive hemorrhage, is highly suggestive of an underlying AVM, particularly in a young patient. In his study, 57% cases of ICH secondary to a ruptured AVM were lobar. On the other hand hypertensive SICH occurred mostly in the gangliothalamic region which matches other study (Zafar and Khan, 2008).

In all the relevant studies on the etiology of spontaneous hemorrhage in young adults including the present study failed to determine the etiology in reasonably good number of patients. Several possible explanations can be found. Intracerebral hemorrhage could easily result from a ruptured "cryptic" AVM not detected by arteriography (Golden and Kramer, 1978; Terao et al., 1979). The true incidence of cryptic angiomas remains unknown. Biopsy of the hematoma and its wall appears to be the only way of obtaining valid diagnosis (Bitoh et al., 1982). Obliteration of a ruptured AVM or a saccular aneurysm may result from the primary event or hematoma. That is why some investigators recommend delaying angiography for several weeks for certain patients with otherwise unexplained ICH (Ropper and Davis, 1980). This study was based on data collected from Neurology, Neurosurgery and Medicine ward of a tertiary level hospital. As the sample size was small, the findings may not represent the picture in the population. Majority of the stroke patients are not referred to such a tertiary care hospital and only the more severe cases are admitted.

Conclusion

Although this is a small, hospital-based study, it reveals that young patients with spontaneous ICH represent a heterogenous group. The most common cause for spontaneous ICH in a young adult is a vascular malformation like ruptured AVM. The aetiology as well as the site of bleeding differs from those in the older group. Non-hypertensive causes are more common in younger age group unlike in the older age group where hypertension is the most common cause of ICH.

Acknowledgement

I am grateful to Dr Sharif Uddin Khan and Dr Kazi Mohibur Rahman who did the angiogram (DSA) in appropriate cases and to Dr Rajib Nayan Chowdhury for his valuable suggestions in preparing the manuscript.

Funding Information

The study was not funded by any authority.

Author's Contributions

Mohammad Enayet Hussain: Was involved in protocol preparation, data collection, literature search up to manuscript writing.

Quazi Deen Mohammad, Monsur Habib, Md. Azharul Hoque, Md. Badrul Alam: Were involved in manuscript preparation.

Md. Abdullah Yusuf: Was involved in statistical analysis.

Ethics

Informed written consent was taken from all patients. Ehical approval for the study was obtained from the Ethical review committee of Dhaka Medical College.

References

- Bevan, H., K. Sharma and W. Bradley, 1990a. Stroke in young adults. Stroke, 21: 382-386. DOI: 10.1161/01.STR.21.3.382
- Bevan, H., K. Sharma and W. Bradley, 1990b. Stroke in young adults. Stroke, 21: 382-386. DOI: 10.1161/01.STR.21.3.382
- Bitoh, S., H. Hasegawa, M. Fujiwara and M. Sakurai, 1982. Angiographically occult vascular malformations causing intracranial hemorrhage. Surg. Neurol., 17: 35-42.

DOI: 10.1016/0090-3019(82)90039-8

- Broderick, J., 1994. Intracerebral Hemorrhage. In: Handbook of Neuroepidemiology, Gorelick, P. and M. Alter (Eds.), NY: Marcel Dekker Inc, New York, ISBN-10: 0824792424, pp: 141-167.
- Caplan, L., D.B. Hier and G. Banks, 1982. Current concept of cerebrovascular disease-stroke: Stroke and drug abuse stroke and drug abuse. Stroke, 13: 869-872. DOI: 10.1161/01.STR.13.6.869

- Drury, I., J.P. Whisnant and W.M. Garraway, 1984. Primary intracerebral hemorrhage: Impact of CT on incidence. Neurology, 34: 653-657. DOI: 10.1212/WNL.34.5.653
- Fuh, J.L., H.C. Liu, S.J. Wang, Y.K. Lo and L.S. Lee, 1994. Nontraumatic hemorrhagic stroke in young adults in Taiwan. J. Stroke, Cerebrovasc. Dis., 4: 101-105. DOI: 10.1016/S1052-3057(10)80117-X
- Golden, J.B. and R.A. Kramer, 1978. The angiographically occult cerebrovascular malformation report of three cases. J. Neurosurg, 48: 292-296. DOI: 10.3171/jns.1978.48.2.0292
- Hayward, R.D., 1976. Intracranial arteriovenous malformations. Observations after experience with computerised tomography. J. Neurol. Neurosur. Psychiatry, 39: 1027-1033. DOI: 10.1136/jnnp.39.10.1027
- Hilton-Jones, D. and C.P. Warlow, 1982. The causes of stroke in the young. J. Neurol., 232: 137-143. DOI: 10.1007/BF00313888
- Lacy, J.R., C.M. Filley, M.P. Earnest and N.R. Graff-Radford, 1984. Brain infarction and hemorrhage in young and middle-aged adults. West J. Med., 141: 329-334.
- Lin, C.L. and S.L. Howng, 1997. Nontraumatic intracerebral hemorrhage in young adult. Kaohsiung J. Med. Sci., 13: 237-242. PMID: 9177085
- Mohr, J.P., L.R. Caplan, J.W. Melski, R.J. Goldstein and G.W. Duncan *et al.* 1978. The harvard cooperative stroke registry: A prospective registry. Neurology, 28: 754-762. DOI: 10.1212/WNL.28.8.754
- Nencini, P., D. Inzitari, M.C. Baruffi, L. Fratiglioni and R. Gagliardi *et al.*, 1988. Incidence of stroke in young adults in Florence, Italy. Stroke, 19: 977-981. DOI: 10.1161/01.STR.19.8.977
- Ropper, A.H. and K.R. Davis, 1980. Lobar cerebral hemorrhages: Acute clinical syndromes in 26 cases. Ann. Neurol., 8: 141-147. DOI: 10.1002/ana.410080203
- Ruiz-Sandoval, J.L., C. Cantu and F. Barinagarrementeria, 1999. Intracerebral hemorrhage in young people: Analysis of Risk Factors, Location, Causes and Prognosis. Stroke, 30: 537-541. DOI: 10.1161/01.STR.30.3.537
- Terao, H., T. Hori, M. Matsutani and R. Okeda, 1979. Detection of cryptic vascular malformations by computerized tomography report of two cases. J. Neurosurg, 51: 546-551.

DOI: 10.3171/jns.1979.51.4.0546

- Toffol, G.J., J. Biller and H.P. Adams, 1987a. Nontraumatic intracerebral hemorrhage in young adults. Arch. Neurol., 44: 483-485. DOI: 10.1001/archneur.1987.00520170013014
- Toffol, J.C., J. Biller and H.P. Adams, 1987b. Nontraumatic intracerebral hemorrhage in young adults. Arch. Neurol., 44: 483-485. DOI: 10.1001/archneur.1987.00520170013014

- Wolf, P.A., J.L. Cobb and R.B. Agostino, 1992.
 Epidemiology of Stroke. In: Stroke: Pathophysiology, Diagnosis and Management, H.J.M. Barnett, J.P. Mohr, B. Stein, F. Yatsu (Eds.), NY: Churchill Livingstone, New York, pp: 6-6.
- Zafar, A. and F.S. Khan, 2008. Clinical and radiological features of intracerebral haemorrhage in hypertensive patients. J. Pak. Med. Assoc., 58: 356-358. PMID: 18988404